

BEST AVAILABLE COPY

1 / 3

FIGURE 1

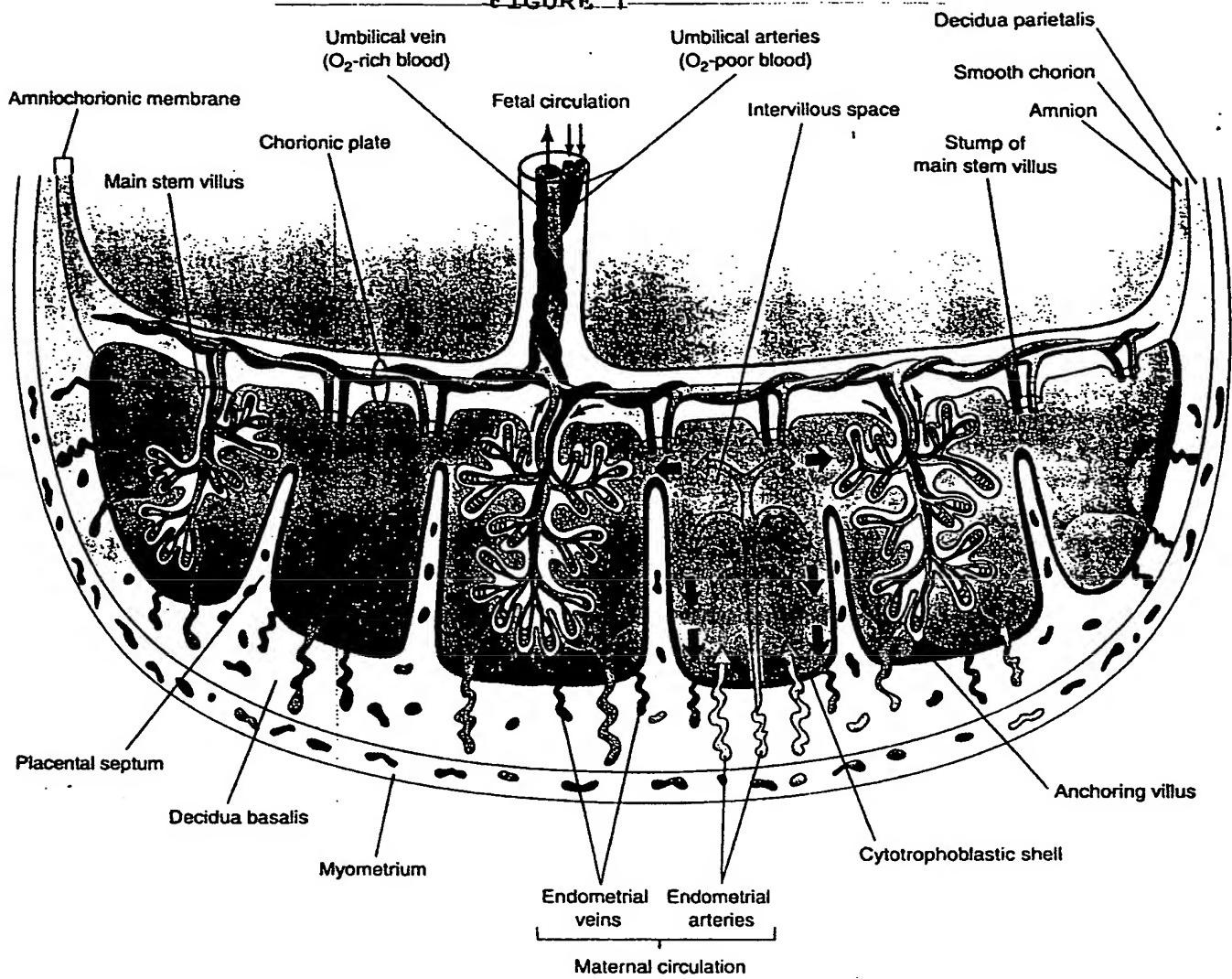

Figure 1. Transverse section of full-term placenta showing position of the amnion.

BEST AVAILABLE COPY

2/3

FIGURE 2



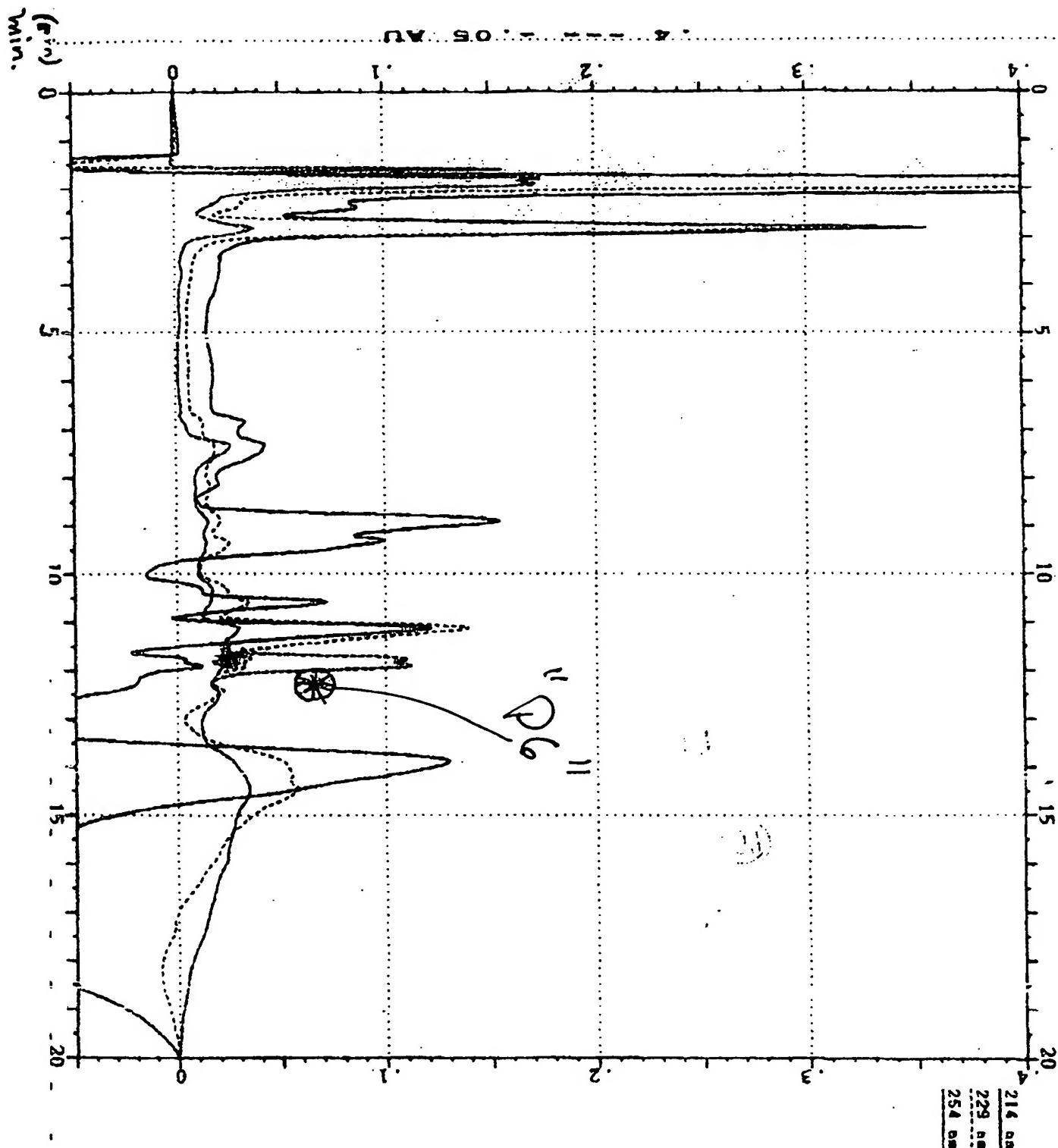

BEST AVAILABLE COPY

3/3

FIGURE 3

